

Amoxicillin-induced drug reaction with eosinophilia and systemic symptoms syndrome; a case report

Baraka Alphonse¹, Francisca Komanya², Ng'weina Magitta³, Shani Deodatus⁴, and Emmanuel Sindato³

¹the benjamin mkapa hospital

²The Benjamin Mkapa Hospital

³University of Dodoma, Dodoma Tanzania

⁴Benjamin Mkapa Hospital

September 11, 2023

Hosted file

DRESS_Case report_10.09.23.docx available at <https://authorea.com/users/633926/articles/664537-amoxicillin-induced-drug-reaction-with-eosinophilia-and-systemic-symptoms-syndrome-a-case-report>







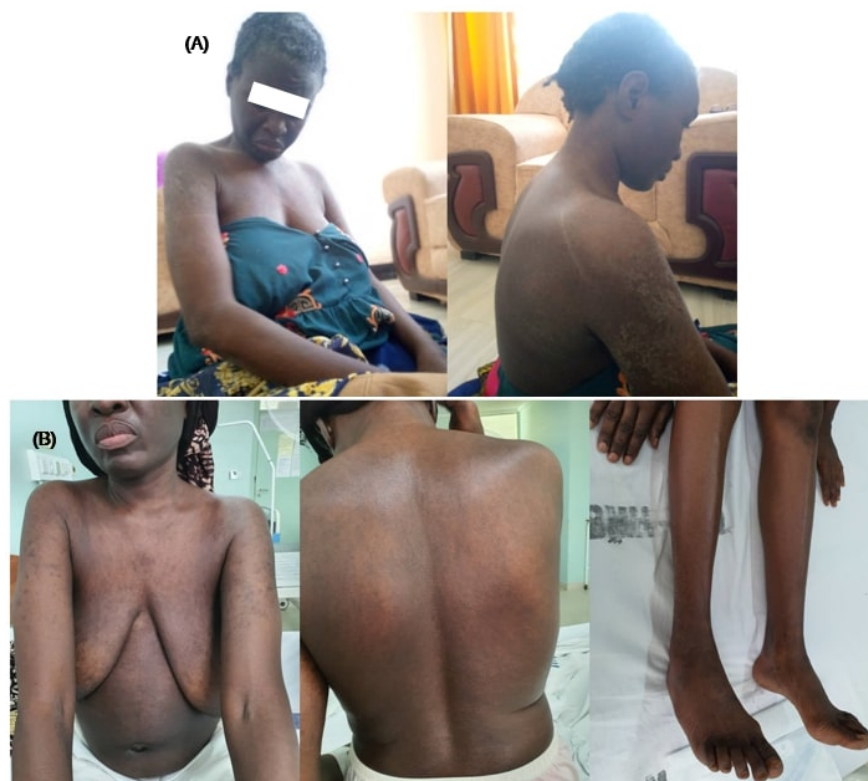

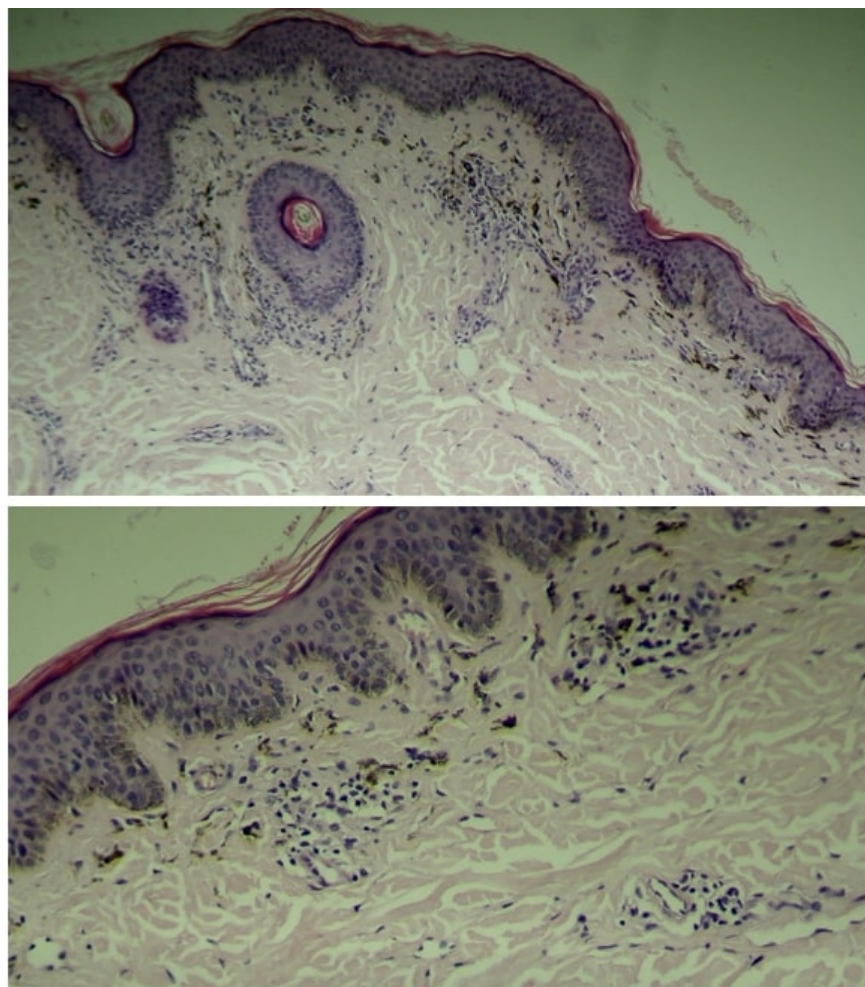

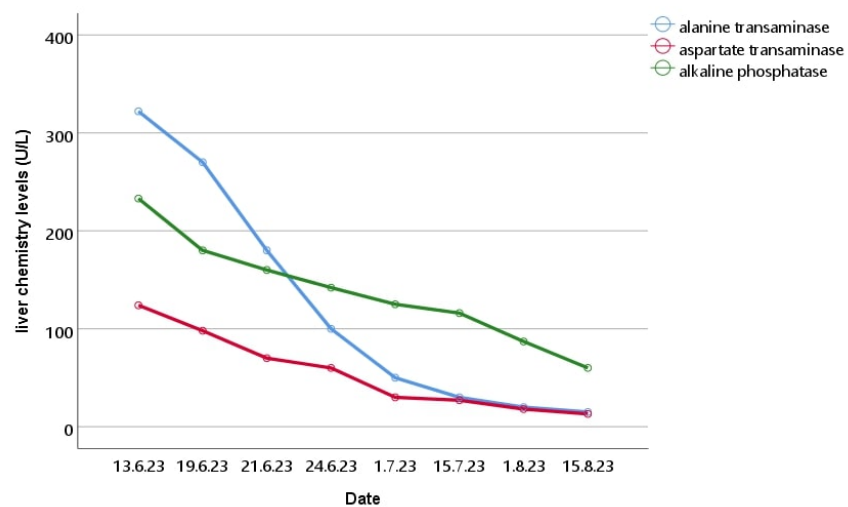

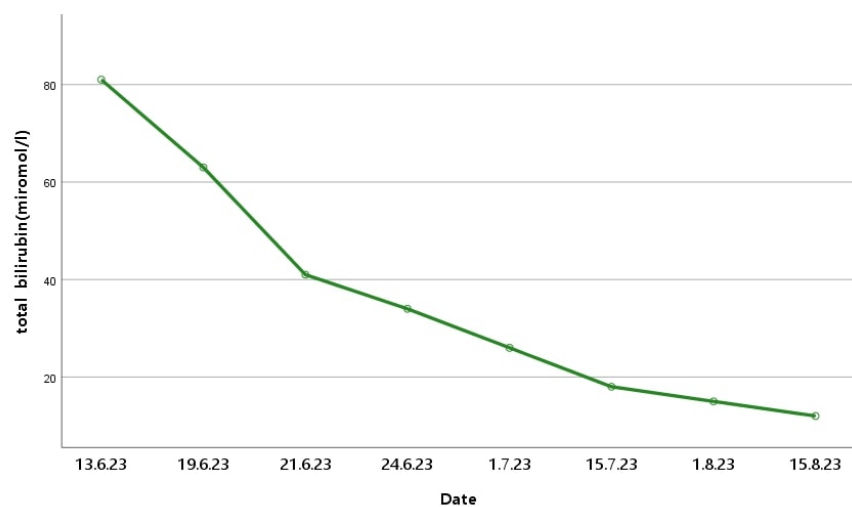

Hosted file

table 1.docx available at <https://authorea.com/users/633926/articles/664537-amoxicillin-induced-drug-reaction-with-eosinophilia-and-systemic-symptoms-syndrome-a-case-report>